

Issels Immuno-Oncology

Hodgkin's Lymphoma

Complete Long Term Remission Of A Hodgkin's Lymphoma Achieved Through Issels Treatment Combined With Low Dose Chemotherapy

Patient F.T., Born in 1952, file No. 138/71

Reveals no recurrence, patient leading normal life.

TREATMENT HISTORY [First Diagnosis](#) | [Issels Treatment](#)



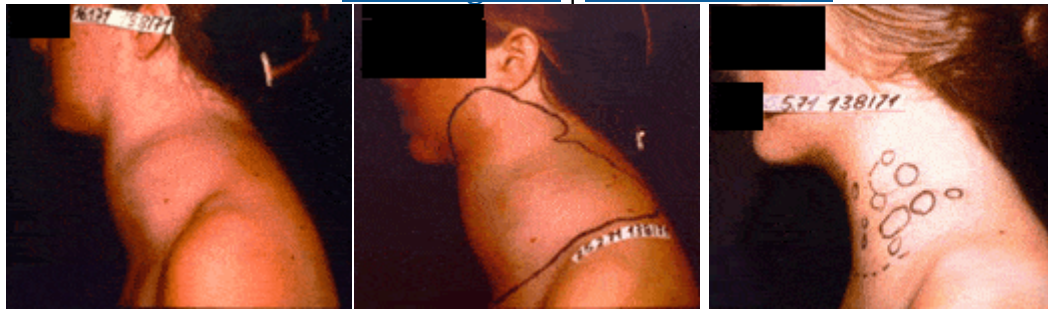

First Diagnosis

1969

Histology, University of Southern California, Los Angeles: Morbus Hodgkin (Hodgkin's lymphoma) left side of neck

No conventional treatment, quick progression in 1970

Issels Treatment

January 1971

Admission to Dr. Issels' hospital. 16 weeks of Issels Treatment (comprehensive immunotherapy) combined with low dose chemotherapy

March 1971

Remission of tumor mass

Follow-up until 1979

Reveals no recurrence, patient leading normal life.

Issels Immuno-Oncology

DISCLAIMER: No claim is made that patients with similar diagnosis and/or treatment(s) will respond to the same extent as the patients shown. All testimonials have been provided voluntarily to share a patient's experience with the Issels Treatment and their state of health at the time. Some patients may have passed away due to age or disease. None of these patients received compensation or are related to the Issels Treatment Centers.