# **Issels Immuno-Oncology**

# Primary Osteosarcoma of Right Thigh

Complete Long Term Remission of a Primary Osteosarcoma of Right Thigh Through the Issels Treatment Without Standard Treatment

# Patient G.P. Born 1957, file No. 447/67

28 years cancer free without any recurrence. Patient got married and became a mother of 4 and emigrated to Australia.

TREATMENT HISTORY First Diagnosis | Issels Treatment

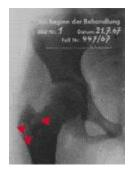

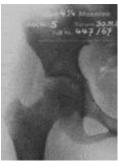

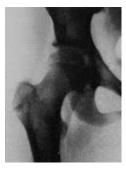

July 21, 1967

Nov 30, 1967

Nov 1969

## **First Diagnosis**

# Iune 1967

Histology, Prof. Gloggengiesser, Munich: Reticular sarcoma. Amputation of leg recommended.

Father refused all conventional therapy.

#### **Issels Treatment**

### <u>July 1967</u>

Admission to Dr. Issels' hospital with untreated primary reticular sarcoma.

Radiological findings on admission: On the right trochanter within a triangular field of 4:2:1 several circular foci of decalcification.

July to September 1967

Eight weeks of Issels Treatment. Partial remission.

November 1967

**Complete Remission.** 

#### Follow-up until 1995

### **Winter 1969**

The patient won a skiing competition.

Revealed 28 years cancer free without any recurrence. Patient got married and became a mother of 4 and emigrated to Australia.

# **Issels Immuno-Oncology**

DISCLAIMER: No claim is made that patients with similar diagnosis and/or treatment(s) will respond to the same extent as the patients shown. All testimonials have been provided voluntarily to share a patient's experience with the Issels Treatment and their state of health at the time. Some patients may have passed away due to age or disease. None of these patients received compensation or are related to the Issels Treatment Centers.