

# Issels Immuno-Oncology

## Recurring Inflammatory Breast Cancer

Complete Long Term Remission of a Recurring Inflammatory Breast Cancer Through Immunobiological Issels Treatment without Standard Therapy – Follow-up: 13 years cancer-free

**H.B., Born 1897, File 597/66**

**Cancer-free survival of 13 years without any recurrence and without any further treatment.**

TREATMENT HISTORY [First Diagnosis](#) | [Standard Treatment](#) | [Issels Treatment](#)



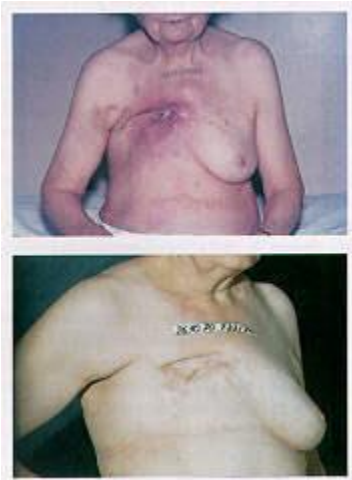

### First Diagnosis

August 1966

#### **Mastectomy right side**

Histology, Prof. Schoepfer, Darmstadt, specimen No. 9363-64/66) : Macrocellular solid carcinoma infiltrating nearly all of the breast tissues.

### Standard / Conventional Treatment

October 1966

First recurrence

December 1966

**Inflammatory ulcerating skin lesion of the right anterior chest wall....with 4 raised metastases up to cherry size.**

# Issels Immuno-Oncology

## Issels Treatment

December 1966 to February 1967

Ten weeks of intensive immunobiological treatment at the Issels hospital without any conventional treatment, followed by 6 months of outpatient treatment at home.

February 1967

Partial remission.

May 1967

**Complete remission.**

## Follow-up until 1971

**Cancer free survival of 13 years without any recurrence and without any further treatment.**

DISCLAIMER: No claim is made that patients with similar diagnosis and/or treatment(s) will respond to the same extent as the patients shown. All testimonials have been provided voluntarily to share a patient's experience with the Issels Treatment and their state of health at the time. Some patients may have passed away due to age or disease. None of these patients received compensation or are related to the Issels Treatment Centers.